

Improvement in cardiac function after renal transplantation in four patients with severe left ventricular systolic dysfunction

Emre Aslanger ¹, Ayça Türer Cabbar* ¹, Burak Hünük* ¹, Mustafa Aytekin Şimşek* ¹, Fırat Demircan** ¹, Süheyla Apaydın*** ¹, Gürkan Telliöğlü** ¹, Muzaffer Murat Değertekin* ¹

Department of Cardiology, Faculty of Medicine, Marmara University Pendik Training and Research Hospital; İstanbul-Turkey

Departments of *Cardiology, and **Transplantation Surgery, ***Nephrology, Faculty of Medicine, Yeditepe University; İstanbul-Turkey

Introduction

Heart failure (HF) is at least 10 times more frequent in patients with chronic kidney disease (CKD) than in the general population and its prevalence increases with deteriorating renal function, reaching up to 70% in patients with end-stage renal disease (ESRD) (1, 2). The mortality rate doubles when a clinical diagnosis of HF is established (3). The prognosis is poor without transplantation, and longer waiting times result in more, and eventually irreversible, cardiac dysfunction. However, as HF is also associated with increased perioperative morbidity and

mortality, the majority of the patients are reluctantly evaluated for and frequently denied of renal transplantation (4).

Here, we report four cases with severe left ventricular systolic dysfunction (LVSD) in whom systolic function dramatically recovered after renal transplantation.

Case Reports

The study was undertaken at the Yeditepe University Hospital, İstanbul. Written informed consent was obtained from the patients for sharing their relevant medical history and laboratory results.

Case 1

A 47-year-old male was referred to our cardiology outpatient clinic for evaluation for renal transplantation. He complained of peripheral edema but denied severe exertional limitation (Table 1). On his echocardiogram, his left ventricular ejection fraction (LVEF) and global longitudinal strain (GLS) were severely depressed (Fig. 1, Table 2). At another hospital, he had been evaluated for renal transplantation but found not to be suitable and recommended an implantable cardioverter-defibrillator instead. He refused in case it precludes renal transplantation and wanted to consult elsewhere. At our center, a renal transplantation from a living donor was performed. A beta-blocker and an angiotensin converting enzyme inhibitor were prescribed. After 3 months, his cardiac functions were significantly improved (Fig. 1, Video 1). The patient still enjoys a good health.

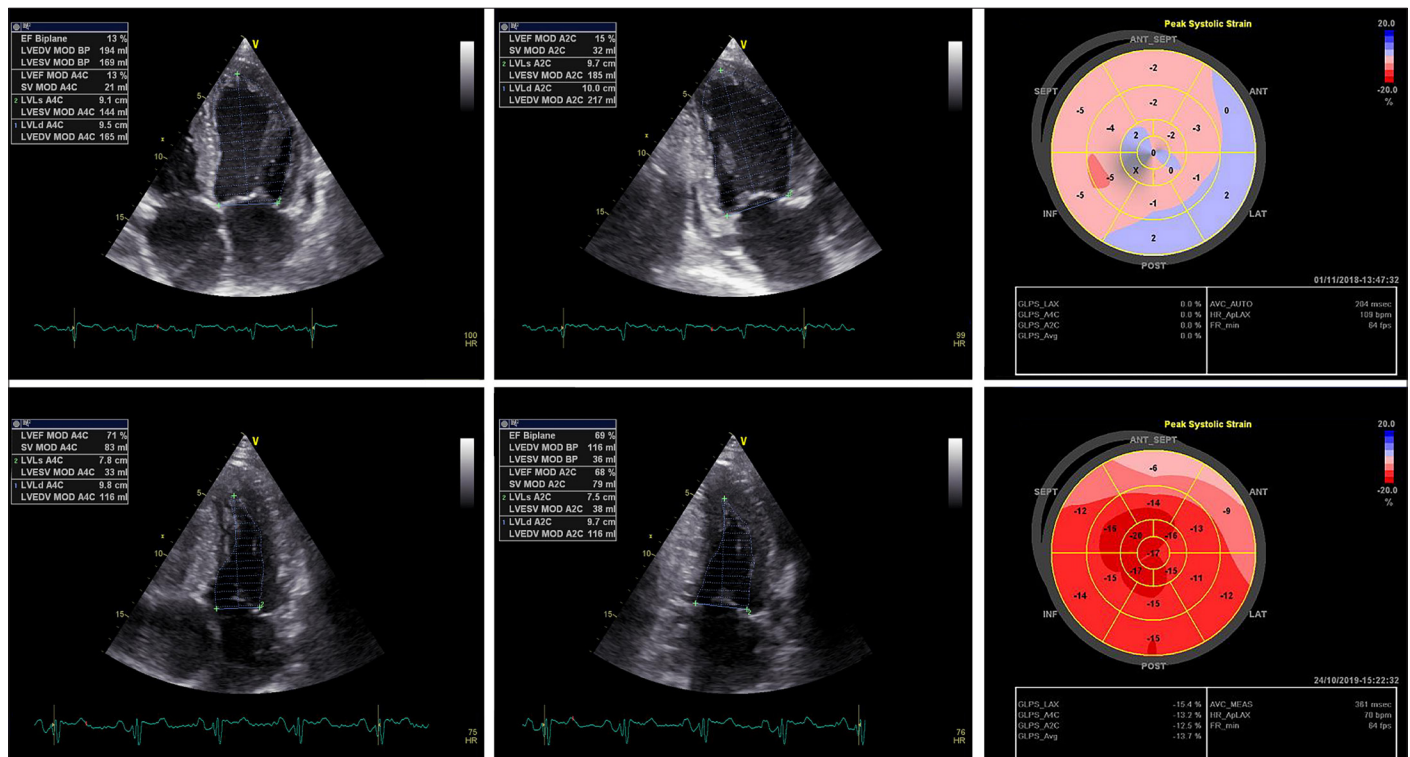

Figure 1. Pre- (upper panel) and post-transplant (lower panel) echocardiographic images from case #1 indicate a substantial improvement in left ventricular ejection fraction, left ventricular volumes, and global longitudinal strain. See Table 2 and Video 1

Table 1. Baseline characteristics

	Case #1	Case #2	Case #3	Case #4
Age/sex	47/male	57/female	49/male	23/male
HT	+	-	+	+
DM	-	-	+	-
Smoking	+	-	+	-
HL	-	-	-	-
CAD	-	-	-	-
CKD etiology	Hypertensive nephrosclerosis	Crescentic glomerulonephritis	Vesicoureteral reflux	Crescentic/Ig A glomerulonephritis
Duration of dialysis	36 months	5 months	18 (before the 1 st Tx)+4 months	12 months
Previous transplantation	-	-	Yes (2005)	-
Coronary angiogram	Normal (2017)	Normal (2019)	Normal (2018)	- MPS (2020 – no ischemia)
Baseline therapy	Acetylsalicylic acid, benidipine	Prednisolone, folic acid, furosemide	Anti-phosphate, folic acid, furosemide	Amlodipine, doxazosin, ramipril
Potential cardiotoxic drug history	No	No	No	No
Pre-Tx NYHA	II	IV	II-III	II-III

CAD - coronary artery disease; CKD - chronic kidney disease; DM - diabetes mellitus; HL - hyperlipidemia; HT - hypertension; MPS - myocardial perfusion scintigraphy; NYHA - New York Heart Association; Tx - transplantation

Case 2

A 57-year-old female was referred to our cardiology outpatient clinic for evaluation for renal transplantation. She complained of orthopnea, edema, and severe functional limitation (Table 1). She had no prior cardiac history, and a recent coronary angiogram was completely normal. Because of the clinical picture, she was found not to be suitable for renal transplantation at another center. Her echocardiogram revealed an LVEF of 26%, a GLS of -7.8%, and severe mitral regurgitation. After an intensive dialysis program, she underwent kidney transplantation from a living donor. A beta-blocker was started. After 7 months, her LVEF normalized and mitral regurgitation significantly diminished (Table 2). She is completely asymptomatic and has an excellent functional capacity.

Case 3

A 49-year-old male was referred to our cardiology outpatient clinic. He had a history of hypertension and diabetes for 10 years. On his echocardiogram, LVEF was 30% with a significantly dilated left ventricle, severe diastolic dysfunction, and global hypokinesia (Table 2). A coronary angiogram was found to be normal. After an intensive dialysis program, he underwent kidney transplantation from a living donor. A beta-blocker was prescribed. After 6 months, his LVEF normalized, and his functional capacity increased to NYHA class I.

Case 4

A 23-year-old male was referred to our cardiology outpatient clinic. He denied any prior cardiac disease, except hypertension diagnosed after CKD. On his echocardiogram, LVEF was 27%

with a dilated left ventricle, severe diastolic dysfunction, and global hypokinesia with a GLS of -5.4%. He underwent kidney transplantation from a living donor. He was prescribed an angiotensin converting enzyme inhibitor and a beta-blocker. At his 8-month follow-up, his LVEF was completely normalized, and his GLS decreased to -11%. The functional capacity increased to NYHA class I.

Discussion

Our report supports the fact that renal transplantation can lead to substantial improvements in cardiac structure and functions in patients with CKD and HF, even in those with severe LVSD. LVEF, GLS, left ventricular diastolic function, left ventricular volumes and mass, secondary mitral regurgitation, and pulmonary artery pressure all improved along with functional capacity and symptoms.

Heart failure with recovered ejection fraction (HFrecEF) is a recently introduced term to define the patients with an LVEF <40% at baseline, absolute improvement of ≥10% in LVEF, and a final LVEF of >40%. Although these patients retain many molecular features of the failing heart and a high risk of recurrence, they have a significantly better prognosis than the patients not exhibiting such a recovery in LVEF. Female sex, younger age, non-ischemic etiology, and shorter duration of HF are associated with higher rates of LVEF recovery (5). Our cases have several of these characteristics in common: (1) the patients were young; (2) the duration of dialysis was limited; and (3) other major causes of LVSD, mainly coronary artery disease, were excluded. This is in accordance with a previous study which

Table 2. Echocardiographic findings

	Case #1		Case #2		Case #3		Case #4	
	Preoperative	Postoperative	Preoperative	Postoperative	Preoperative	Postoperative	Preoperative	Postoperative
LVEF	15%	69%	26%	61%	30%	65%	28%	67%
GLS	-1%	-13.7%	-7.8%	-19.4%	-11.5%	-16.6%	-5.4%	-11%
LV diastolic dysfunction	Grade 3	Grade 1	Grade 3	Grade 1	Grade 3	Grade 1	Grade 2	Grade 1
IVS, mm	17	16	13	11	16	14	15	14
PW, mm	16	16	12	11	15	13	16	15
LVEDd mm	54	51	57	45	71	55	60	42
LVESd mm	51	35	48	30	62	37	50	28
LAD mm	48	44	46	37	41	40	42	27
LVEDV mL	194	116	148	65	265	86	228	162
LVESV mL	169	36	109	25	185	48	162	52
LV mass, g	435	338	236	124	494	261	348	196
LV mass index, g.m ⁻²	212	165	191	83	270	142	228	162
Mitral regurgitation	Mild	Mild	Severe	Mild	Mild	Trivial	Mild	Trivial
sPAP, mm Hg	50	30	45	25	30	20	35	20

IVS - interventricular septum; GLS - global longitudinal strain; LAD - left atrial anteroposterior diameter; LV - left ventricle; LVEDd - left ventricular end-diastolic diameter; LVEDV - left ventricular end-diastolic volume; LVEF - left ventricular ejection fraction; LVESd - left ventricular end-systolic diameter; LVESV - left ventricular end-systolic volume; sPAP - systolic pulmonary artery pressure; PW - posterior wall

showed that the younger age and shorter time in dialysis were associated with a significant improvement in LVEF after renal transplantation (6). The age probably reflects the recovery potential of physiologic functions and the duration of the underlying disease as the duration of dialysis also possibly does. Although there may be a critical threshold at which the burden created by the uremic milieu causes irreversible damage, our cases indicate that it cannot be deduced from the level of the cardiac dysfunction. The absence of significant ischemia excludes the foremost competing cause for HF, namely ischemic heart disease; however, it is not known whether a similar improvement in cardiac functions could be seen in patients with significant coronary artery disease.

The clinical history of our patients partially reflects the general hesitancy for offering renal transplantation to patients with HF. Unfortunately, renal transplantation is underutilized in these patients, as evidenced by the frequency of LVSD in renal transplantation cohorts being much lower than that in patients with ESRD (1, 6). The favorable impact of kidney transplantation on cardiac function is probably far less appreciated in real clinical practice, despite being repeatedly reported previously (1, 6-10). The mechanism underlying the improvement in cardiac structure and functions after renal transplantation is not completely understood. It is possible that a combination of different factors is responsible, including the correction of volume and pressure overload (1), the restoration of normal hemoglobin levels (6), the clearance of uremic toxins (11), and being able to take heart failure medications. Although the majority of our patients were prescribed mortality-reducing heart failure medications with an

expectation of benefit as shown in similar clinical scenarios (12-14), the role of these drugs in the improvement of LV functions in post-transplant patients is not yet established. The main mechanism of improvement in this subset may simply be the elimination of the offending cause, such as hypervolemia, pressure overload, uremic toxins, etc. Alternatively, these patients might have just shared the common predictors observed in HFrecEF registries (younger age, limited HF duration, etc.) and responded well to HF medications, institution and/or titration of which was facilitated by renal transplantation (15, 16). The improvement in cardiac functions is not merely a laboratory finding, (17) it has been shown that an improvement in LVEF >10% following kidney transplantation in patients with baseline LVSD is associated with a better chance of survival (6).

From the cardiology perspective, these findings have two important implications:

- Cardiologists should be aware that renal transplantation constitutes an exceptional HF treatment that results in unparalleled improvement in cardiac functions, at least in a subgroup of patients with HF
- They should assume a more active role during perioperative evaluation to encourage the transplantation team and should not recommend against operation solely because of severely depressed LVEF. On the contrary, the combination of ESRD and HF may be regarded as an earlier need for renal transplantation in selected patients.

Considering the long waiting times in cadaveric transplantation lists, the possibility of transplantation from a living donor should be actively searched and considered in the patients with

HF and ESRD to limit the waiting time for transplantation and to preclude further cardiac deterioration.

Conclusion

Our report supports the notion that renal transplantation can lead to substantial improvements in cardiac structure and functions, even in patients with severe LVSD at baseline. Patients with ESRD and accompanying HF should be encouraged to undergo renal transplantation, preferably from a living donor, to limit the waiting time for transplantation.

Informed consent: Written informed consent was obtained from the patients for sharing their relevant medical history and laboratory results.

Video 1. Pre- (a and b) and post-transplant (c and d) echocardiographic images from case #1 indicate a substantial improvement in left ventricular systolic performance and left ventricular mass and volumes

References

1. Wali RK, Wang GS, Gottlieb SS, Bellumkonda L, Hansalia R, Ramos E, et al. Effect of kidney transplantation on left ventricular systolic dysfunction and congestive heart failure in patients with end-stage renal disease. *J Am Coll Cardiol* 2005; 45: 1051-60. [\[Crossref\]](#)
2. Silverberg D, Wexler D, Blum M, Schwartz D, Iaina A. The association between congestive heart failure and chronic renal disease. *Curr Opin Nephrol Hypertens* 2004; 13: 163-70. [\[Crossref\]](#)
3. Harnett JD, Foley RN, Kent GM, Barre PE, Murray D, Parfrey PS. Congestive heart failure in dialysis patients: prevalence, incidence, prognosis and risk factors. *Kidney Int* 1995; 47: 884-90. [\[Crossref\]](#)
4. House AA, Wanner C, Sarnak MJ, Piña IL, McIntyre CW, Komenda P, et al.; Conference Participants. Heart failure in chronic kidney disease: conclusions from a Kidney Disease: Improving Global Outcomes (KDIGO) Controversies Conference. *Kidney Int* 2019; 95: 1304-17. [\[Crossref\]](#)
5. Wilcox JE, Fang JC, Margulies KB, Mann DL. Heart Failure With Recovered Left Ventricular Ejection Fraction: JACC Scientific Expert Panel. *J Am Coll Cardiol* 2020; 76: 719-34. [\[Crossref\]](#)
6. Hawwa N, Shrestha K, Hammadah M, Yeo PSD, Fatica R, Tang WHW. Reverse Remodeling and Prognosis Following Kidney Transplantation in Contemporary Patients With Cardiac Dysfunction. *J Am Coll Cardiol* 2015; 66: 1779-87. [\[Crossref\]](#)
7. Burt RK, Gupta-Burt S, Suki WN, Barcenas CG, Ferguson JJ, Van Buren CT. Reversal of left ventricular dysfunction after renal transplantation. *Ann Intern Med* 1989; 111: 635-40. [\[Crossref\]](#)
8. Parfrey PS, Harnett JD, Foley RN, Kent GM, Murray DC, Barre PE, et al. Impact of renal transplantation on uremic cardiomyopathy. *Transplantation* 1995; 60: 908-14. [\[Crossref\]](#)
9. Ferreira SR, Moisés VA, Tavares A, Pacheco-Silva A. Cardiovascular effects of successful renal transplantation: a 1-year sequential study of left ventricular morphology and function, and 24-hour blood pressure profile. *Transplantation* 2002; 74: 1580-7. [\[Crossref\]](#)
10. Casas-Aparicio G, Castillo-Martinez L, Orea-Tejeda A, Abasta-Jimenez M, Keirns-Davies C, Rebollar-Gonzalez V. The effect of successful kidney transplantation on ventricular dysfunction and pulmonary hypertension. *Transplant Proc* 2010; 42: 3524-8. [\[Crossref\]](#)
11. Hung J, Harris PJ, Uren RF, Tiller DJ, Kelly DT. Uremic cardiomyopathy--effect of hemodialysis on left ventricular function in end-stage renal failure. *N Engl J Med* 1980; 302: 547-51. [\[Crossref\]](#)
12. Cohn JN, Ferrari R, Sharpe N. Cardiac remodeling--concepts and clinical implications: a consensus paper from an international forum on cardiac remodeling. Behalf of an International Forum on Cardiac Remodeling. *J Am Coll Cardiol* 2000; 35: 569-82. [\[Crossref\]](#)
13. Frigerio M, Roubina E. Drugs for left ventricular remodeling in heart failure. *Am J Cardiol* 2005; 96 (12A): 10L-8L. [\[Crossref\]](#)
14. Abboud A, Januzzi JL. Reverse Cardiac Remodeling and ARNI Therapy. *Curr Heart Fail Rep* 2021; 18: 71-83. [\[Crossref\]](#)
15. Wilcox JE, Fonarow GC, Yancy CW, Albert NM, Curtis AB, Heywood JT, et al. Factors associated with improvement in ejection fraction in clinical practice among patients with heart failure: findings from IMPROVE HF. *Am Heart J* 2012; 163: 49-56. [\[Crossref\]](#)
16. Perry A, Loh F, Adamo L, Zhang KW, Deych E, Foraker R, et al. Unsupervised cluster analysis of patients with recovered left ventricular ejection fraction identifies unique clinical phenotypes. *PLoS One* 2021; 16: e0248317. [\[Crossref\]](#)
17. Aimo A, Gaggin HK, Barison A, Emdin M, Januzzi JL Jr. Imaging, Biomarker, and Clinical Predictors of Cardiac Remodeling in Heart Failure With Reduced Ejection Fraction. *JACC Heart Fail* 2019; 7: 782-94. [\[Crossref\]](#)

Address for Correspondence: Dr. Emre Aslanger,
Marmara Üniversitesi Tıp Fakültesi, Pendik Eğitim ve Araştırma Hastanesi,
Kardiyoloji Anabilim Dalı, İstanbul-Türkiye
Phone: +90 216 625 45 45
E-mail: mr_aslanger@hotmail.com

©Copyright 2021 by Turkish Society of Cardiology -
Available online at www.anatoljcardiol.com
DOI:10.5152/AnatolJCardiol.2021.68295

