

Rheumatic involvement of the cleft mitral valve

A 67-year-old female patient was referred to our transesophageal echocardiography (TEE) laboratory for the evaluation of the severity of valve pathologies. Two-dimensional (2-D) transthoracic echocardiography (TTE) revealed rheumatic mitral valve with moderate mitral regurgitation (MR), moderate mitral stenosis (MS), and severe tricuspid regurgitation (TR). In 2-D TEE, we also identified rheumatic mitral valve with moderate MR and MS (Fig. 1, Video 1–3); 2-D and three-dimensional (3-D) TEE were obtained with the same machine (transducer X7-2t, Philips Electronics, Andover, MA). Live/Real-time 3D rather than off-line post-processing and 3-D reconstruction were performed. 3-D TEE revealed cleft-like defect on P₂ scallop of posterior mitral leaflet (Fig. 2a, Video 4). 3-D TEE color Doppler confirmed that the regurgitation originated from where the cleft-like defect was (Fig. 2b, Video 5); herein, we saw a cleft mitral valve with rheumatic involvement. 3-D TEE provides comprehensive anatomical overview by showing the valve from enface view and the 3-D TEE color Doppler helps to distinguish the exact localization of regurgitation.

Video 1. Four chamber view; two-dimensional transesophageal echocardiography which shows rheumatic involvement of mitral valve.

Video 2. 60° view; two-dimensional transesophageal echocardiography with color Doppler. Moderate mitral regurgitation is seen.

Video 3. Long-axis view; two-dimensional transesophageal echocardiography with color Doppler. Moderate mitral regurgitation is seen.

Video 4. Live/Real-time three-dimensional transesophageal echocardiography shows cleft-like defect on P₂ scallop of the posterior mitral leaflet.

Video 5. Live/Real-time three-dimensional transesophageal echocardiography with color Doppler shows regurgitation from cleft-like defect.

Begüm Uygur, Hale Ünal Aksu, Abdurrahman Eksik
 Department of Cardiology, İstanbul Mehmet Akif Ersoy Thoracic and Cardiovascular Surgery Training and Research Hospital, İstanbul-Turkey

Address for Correspondence: Dr. Begüm Uygur
 İstasyon Mah. Turgut Özal Bulvarı No:11
 Küçükçekmece, İstanbul-Türkiye, E-mail: uygurbegum@gmail.com
 ©Copyright 2016 by Turkish Society of Cardiology - Available online at www.anatoljcardiol.com
 DOI:10.14744/AnatolJCardiol.2016.7148

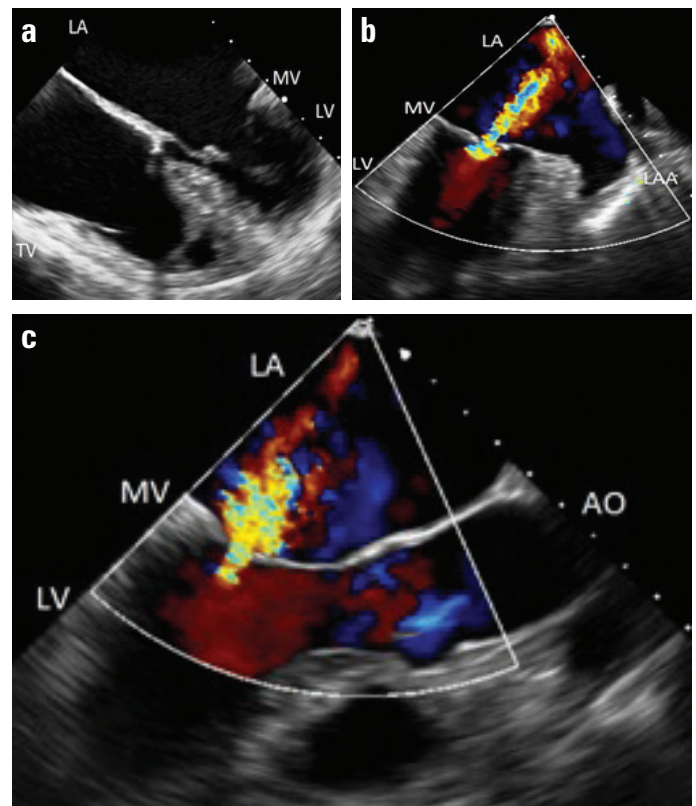

Figure 1. Two-dimensional transesophageal echocardiography (a). Four chamber view. LA-left atrium, LV-left ventricle, MV-mitral valve, RA-right atrium, TV-tricuspid valve are seen (b). 60° view with color Doppler. Mitral regurgitation and left atrial appendage (LAA) are also seen (c). Long-axis view with color Doppler. Mitral regurgitation and the aorta (AO) are seen

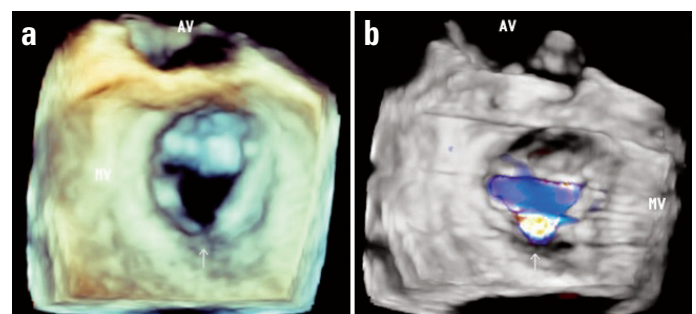

Figure 2. Live/Real-time three-dimensional transesophageal echocardiography (a). Arrow points cleft-like defect on P₂ scallop of posterior mitral leaflet. Aortic valve (AV) and mitral valve (MV) are also seen (b). Live/Real-time three-dimensional transesophageal echocardiography with color Doppler. Arrow points regurgitation from cleft-like defect